

12-1-2006

Neural foundations to moral reasoning and antisocial behavior

Adrian Raine

University of Pennsylvania, araine@sas.upenn.edu

Yaling Yang

University of Southern California

© The author 2006. Published by Oxford University Press. Postprint version. Published in *Social Cognitive and Affective Neuroscience*, Volume 1, Issue 3, December 2006, pages 203-213. Publisher URL: <http://scan.oxfordjournals.org/>

NOTE: At the time of publication, author Adrian Raine was affiliated with the University of Southern California. Effective July 1, 2007, he will be a faculty member in the Department of Criminology and the Department of Psychiatry at the University of Pennsylvania.

This paper is posted at Scholarly Commons. http://repository.upenn.edu/neuroethics_pubs/27
For more information, please contact repository@pobox.upenn.edu.

Raine A and Yang Y: Neural foundations to moral reasoning and antisocial behavior. Social, Cognitive, and Affective Neuroscience 2006;1:203-213.

Adrian Raine and Yaling Yang

Department of Psychology and Neuroscience Program, University of Southern California, USA

A common feature of the antisocial, rule-breaking behavior that is central to criminal, violent and psychopathic individuals is the failure to follow moral guidelines. This review summarizes key findings from brain imaging research on both antisocial behavior and moral reasoning, and integrates these findings into a neural moral model of antisocial behavior. Key areas found to be functionally or structurally impaired in antisocial populations include dorsal and ventral regions of the prefrontal cortex (PFC), amygdala, hippocampus, angular gyrus, anterior cingulate and temporal cortex. Regions most commonly activated in moral judgment tasks consist of the polar/medial and ventral PFC, amygdala, angular gyrus and posterior cingulate. It is hypothesized that the rule-breaking behavior common to antisocial, violent and psychopathic individuals is in part due to impairments in some of the structures (dorsal and ventral PFC, amygdala and angular gyrus) subserving moral cognition and emotion. Impairments to the emotional component that comprises the feeling of what is moral is viewed as the primary deficit in antisocials, although some disruption to the cognitive and cognitive-emotional components of morality (particularly self-referential thinking and emotion regulation) cannot be ruled out. While this neurobiological predisposition is likely only one of several biosocial processes involved in the etiology of antisocial behavior, it raises significant moral issues for the legal system and neuroethics.

Keywords: antisocial; psychopathy; moral; prefrontal; temporal

INTRODUCTION

The burgeoning field of social neuroscience is beginning to provide important insights into the neural mechanisms that underlie the cognitive and affective processes that guide social behavior in everyday life. One particularly important sub-field within this area that has significant societal implications concerns the neural basis to antisocial behavior. The perspective that will be developed here is that there are some similarities between the neural system underlying moral decision-making in normal individuals, and brain mechanisms thought to be impaired in delinquent, criminal, violent and psychopathic populations. We suggest that this is not a chance association but instead represents a neural insight into the etiology of antisocial behavior.

A basic tenet underlying this thesis is that despite some differences in the constructs of childhood conduct disorder, antisocial personality disorder (APD), violence and psychopathy, a critically important common denominator to all is the failure to conform to the commonly accepted mores of society. Clearly, not all 'immoral' behavior is illegal, and not all features of a psychopathic personality pertain to immorality; there is more to antisocial behavior than a breakdown in the neural networks subserving moral thinking and feeling. Nevertheless, the overlap between morality and antisocial disorders is substantial, and it is

argued here that this is partly accounted for by disruption to neural systems common to both.

A general overview of studies of the neural structures impaired in those with persistent and significant antisocial behavior will first be outlined. The developing knowledge-base on neural mechanisms underpinning moral judgment will then be presented, with an emphasis on the best-replicated neural correlates of moral decision-making. Differences and similarities between moral and antisocial neural correlates will be delineated, and a hypothetical description provided of how disruption to both affective and cognitive components of morality may predispose to the rule-breaking that is central to antisocial disorders.

IMAGING FINDINGS ON ANTISOCIAL, VIOLENT AND PSYCHOPATHIC GROUPS

Despite the increasing evidence for neurological impairment in antisocial individuals, very few structural and functional brain imaging studies have been conducted specifically on the recognized medical disorder for antisocial behavior, i.e. APD. For this reason, the following review will include brain imaging studies on antisocial, violent and psychopathic populations as well as those with APD. While these groups make up different populations, the key thesis of this study is that a disruption to the neural systems underlying moral thinking and feeling gives rise to an 'antisocial tendency' (rule-breaking behavior), a key common facet to all antisocial conditions. We group the structural and functional imaging findings based

on anatomical structures as follows: frontal lobe [orbitofrontal cortex (OFC)/dorsolateral prefrontal cortex (DLPFC)], temporal lobe (superior temporal gyrus/amygdala/hippocampus) and other brain areas (parietal lobe/angular gyrus/cingulate cortex).

Frontal lobe

Global prefrontal abnormalities. Prefrontal impairments are, perhaps, the best-replicated finding in the imaging literature on antisocial behavior. Reduced prefrontal glucose metabolism has been observed in murderers compared with normal controls (Raine *et al.*, 1994), while acts of aggressive impulsive behavior have been associated with reduced metabolism in the orbitofrontal, anterior medial frontal, and left anterior frontal regions (Goyer *et al.*, 1994). Using single photon emission computed tomography (SPECT), several studies have found significant correlations between reduced frontal blood flow and increased antisocial, aggressive behaviors (Oder *et al.*, 1992; Kuruoglu *et al.*, 1996; Gerra *et al.*, 1998; Soderstrom *et al.*, 2000, 2002).

These functional impairments are parallel by some evidence for structural prefrontal impairments. Three anatomical MRI (aMRI) studies have found significantly reduced prefrontal gray matter in antisocial and psychopathic individuals (Raine *et al.*, 2000; Yang *et al.*, 2005) and aggressive patients with temporal lobe epilepsy (Woermann *et al.*, 2000), although there is also one null finding (Dolan *et al.*, 2002). Similar findings were reported by Kruei *et al.*, (2004) where a large (16%) reduction in prefrontal gray volume was found in children diagnosed with conduct disorder. However, given the small sample size ($N=10$), this finding was not statistically significant. Although these findings suggest widespread prefrontal deficits in APD, new evidence has begun to accumulate indicating that the abnormality in APD may be localized to the orbitofrontal and dorsolateral prefrontal regions.

Orbitofrontal cortex (OFC). Neurological research has indicated that individuals with orbitofrontal lesions are typically disinhibited, impulsive and unconcerned with the consequences of their behavior (Rolls *et al.*, 1994; Brower and Price, 2001). However, only two aMRI studies to date show reduced gray matter volumes in the OFC in antisocial individuals (Laakso *et al.*, 2002; Yang *et al.*, 2006a). Regarding function, two positron emission tomography (PET) studies have found reduced glucose metabolism in the OFC and medial PFC in impulsive patients and aggressive children (Juhasz *et al.*, 2001; Siever *et al.*, 1999). Similar findings were reported in another two PET studies showing significant negative correlations between aggression and metabolism rate in the OFC and medial frontal cortex (Goyer *et al.*, 1994; Pietrini *et al.*, 2000). In addition, several fMRI studies have shown abnormal OFC activation in impulsive individuals during response inhibition (Horn *et al.*, 2003) and in APD patients during both inhibitory

control (Vollm *et al.*, 2004) and fear-conditioning tasks (Birbaumer *et al.*, 2005).

Dorsolateral Prefrontal Cortex (DLPFC). Patient studies have shown that damage to the DLPFC classically leads to problems in planning, attention shifting, decision-making and perseverative responding (Manes *et al.*, 2002; Gomez-Beldarrain *et al.*, 2004). However, only one structural study to date has assessed prefrontal subregions, finding reduced gray matter volumes in the left DLPFC and the right OFC in alcoholics with antisocial personalities compared with controls (Laakso *et al.*, 2002). Regarding functional studies, reduced metabolism in the DLPFC has been found in aggressive patients (Hirono *et al.*, 2000) and also aggressive children with epilepsy (Juhasz *et al.*, 2001). In addition, two fMRI studies have observed abnormal DLPFC functioning in APD patients during both an emotional task (Schneider *et al.*, 2000) and also in an inhibition task (Vollm *et al.*, 2004).

Temporal lobe

The temporal lobe is the second major brain area traditionally associated with antisocial and aggressive behavior (Raine, 1993). Widespread abnormalities have been reported in several studies. Regarding structure, Kruei *et al.* (2004) found a significant association between early-onset conduct disorder (without substance abuse comorbidity) and smaller temporal gray matter volumes. Similar findings of reduced temporal lobe volume have been reported in both incarcerated psychopaths (Dolan *et al.*, 2002) and in APDs (Barkataki *et al.*, 2006).

Regarding function, two SPECT studies have documented reduced temporal lobe functioning in aggressive patients (Volkow and Tancredi, 1987; Amen *et al.*, 1996). Another SPECT study found significant negative correlations between psychopathy and temporal perfusion, particularly left temporal blood flow (Soderstrom *et al.*, 2002). One fMRI study on violent offenders has shown reduced functioning in the temporal cortex compared with non-aggressive controls (Raine *et al.*, 2001). There are also some failures to observe temporal lobe functional impairments; one PET study of violent offenders failed to observe reduced temporal lobe glucose metabolism (Raine *et al.*, 1997a).

These findings are beginning to confirm global structural and functional temporal lobe abnormalities, although results are not entirely consistent. As now outlined, some studies have attempted to localize abnormalities to the middle, anterior inferior, superior and medial temporal (amygdala and hippocampus) regions.

Middle temporal gyrus. One PET study found reduced bilateral metabolism in the middle temporal gyrus in aggressive children with temporal lobe epilepsy (Juhasz *et al.*, 2001). A recent SPECT study also revealed reduced blood flow in the right middle temporal gyrus in APD patients (Goethals *et al.*, 2005).

Anterior inferior temporal cortex. Using PET, Wong *et al.*, (1997a) found reduced metabolism in the anterior inferior temporal cortex in two separate groups of violent patients. Similar findings were reported in a SPECT study suggesting a significant reduction in regional blood flow in the left anterior inferior temporal cortex (Hirono *et al.*, 2000).

Superior temporal gyrus. One study has revealed activation deficits in antisocial and psychopathic individuals localized to the right posterior superior temporal gyrus in a semantic processing task (Kiehl *et al.*, 2004). Conversely, a second study observed reduced activation in the left hemisphere superior temporal gyrus in a memory task (Kumari *et al.*, 2006).

Medial temporal cortex. In functional terms, two PET and one SPECT studies have found abnormal glucose metabolism in the medial temporal cortex. Volkow *et al.*, (1995) found significantly reduced metabolism in the medial temporal cortex in psychiatric patients with a history of repetitive violent behavior. The other study showed a similar metabolic reduction in the medial temporal lobes in violent offenders (Seidenwurm *et al.*, 1997). Using SPECT, Soderstrom *et al.*, (2000) found significant blood flow reductions in the right medial temporal region in impulsive violent criminals.

Amygdala. Three structural imaging studies have found significant reductions in the volume of the amygdala in violent offenders (Wong *et al.*, 1997b; Tiihonen *et al.*, 2000) and psychopathic individuals (Yang *et al.*, 2006b). Conversely, no volumetric difference have been found in aggressive patients with temporal lobe epilepsy (Trimble and Van Elst *et al.*, 1999; Van Elst *et al.*, 2000), although the latter study also reported a significantly higher rate of amygdala atrophy (20%) in aggressive patients.

In terms of functioning, abnormalities in the amygdala have been found in one PET study one magnetic resonance spectroscopy (MRS) study, and several fMRI studies. In the PET study, Raine *et al.* (1997a) found abnormal functional asymmetries in murderers, showing lower left and increased right amygdala functioning. Critchley *et al.* (2000) using MRS found violent patients with mild mental retardation to have reduced metabolism in the right amygdalo-hippocampal complex compared with non-violent controls. Somewhat surprisingly, two fMRI studies have reported increased amygdala activation in antisocial individuals while viewing negative visual content (Muller *et al.*, 2003) and during an aversive conditioning task (Schneider *et al.*, 2000). In contrast, reduced activation in the amygdala during the processing of affective stimuli has been found in criminal psychopaths (Kiehl *et al.*, 2001), psychopathic individuals (Veit *et al.*, 2002; Birbaumer *et al.*, 2005), and adolescents with conduct disorders (Sterzer *et al.*, 2005).

Hippocampus. Several imaging studies have examined the functional integrity of this region and found

abnormalities in murderers (Raine *et al.*, 1998), criminal psychopaths (Kiehl *et al.*, 2001) and violent offenders (Soderstrom *et al.*, 2000; Critchley *et al.*, 2000). With regard to structure, volumetric reductions in the hippocampus have been found in several aMRI studies of psychopaths (Raine *et al.*, 2004), violent offenders with APD (Laakso *et al.*, 2000), violent psychiatric patients (Kumari *et al.*, 2006; Barkataki *et al.*, 2006) and antisocial alcoholics (Laakso *et al.*, 2001).

Other Brain Areas

Several structural and functional imaging studies have suggested that the parietal lobe (particularly the angular gyrus) and anterior/posterior cingulate gyrus may also be compromised in antisocial groups.

Parietal Lobe. Regarding function, reduced metabolism has been found in the superior parietal cortex in aggressive patients (Hirono *et al.*, 2000), murderers (Raine *et al.*, 1997a) and individuals with impulsive personality disorders (Siever *et al.*, 1999). However, no structural MRI study has been conducted to date showing structural impairments in individuals with APD.

Only two studies to our knowledge have assessed functioning in the angular gyrus in individuals with APD. Both found significantly reduced activation, but in different hemispheres. Raine *et al.*, (1997a) in a PET study found that murderers have reduced glucose metabolism in the left angular gyrus. Using SPECT, Soderstrom *et al.*, (2000) found a significant blood flow reduction in the right angular gyrus in impulsive violent criminals.

Anterior and Posterior Cingulate. Several fMRI studies have provided evidence showing functional impairments in the anterior and posterior cingulate cortex (PCC) in APDs. Five fMRI studies have shown reduced activation in the anterior cingulate cortex (ACC) in criminal psychopaths during an affective memory task (Kiehl *et al.*, 2001), APD patients during a working memory task (Kumari *et al.*, 2006), psychopaths during a fear-conditioning task (Birbaumer *et al.*, 2005), and conduct disorder patients during viewing of negative emotional pictures (Sterzer *et al.*, 2005). In addition, an abnormal activation pattern was reported in APD patients during a response inhibition task (Vollm *et al.*, 2004). With regard to the PCC, two functional imaging studies have also found reduced activation in this region in criminal psychopaths (Kiehl *et al.*, 2001) and aggressive patients (New *et al.*, 2002).

Summary and Interpretation of Imaging Findings in Antisocial Populations

A fairly sizable imaging literature has now been built up on functional and (to a lesser extent) structural brain abnormalities in diverse antisocial groups, although for some structures such as the amygdala and hippocampus, the precise pattern of results is somewhat complex. Taken together, the best-replicated brain imaging abnormality

found to date across a wide variety of antisocial groups, across structure and function and across different imaging methodologies is the PFC. While dysfunction in the OFC may be associated with poor inhibitory control, emotional decision-making and reward/punishment processing in antisocial individuals, the additional involvement of DLPFC dysfunction may also predispose to response perseveration (life-long 'revolving door' antisocial behavior despite repeated punishment), and poor planning/organization (resulting in an occupationally and socially dysfunctional lifestyle).

In addition to the PFC, there is increasing evidence for structure/function impairments in the amygdala (poor fear conditioning), hippocampus (emotion regulation and contextual fear conditioning), temporal cortex (language and memory), anterior cingulate (autonomic functions and emotion regulation) and initial evidence for reduced functioning in the angular gyrus (reading and arithmetic—potentially predisposing to school/occupational failure). Impairments to varying degrees have been documented in antisocial populations in all these neurocognitive processes. It is clear that multiple brain regions may contribute to antisocial behavior for different reasons. Furthermore, future research needs to move beyond the simple identification of single structures impaired in antisocials to the more complex delineation of the neural circuits that are impaired. In all likelihood, no single brain structure is critical in the development of antisocial behavior. Instead, the greater the number of neural impairments across different cognitive and affective domains related to an antisocial lifestyle, the higher the likelihood of an antisocial outcome. The remainder of this article outlines how impairments to the circuitry underlying morality may be one such important additional risk factor for the antisocial spectrum of disorders.

NEUROLOGICAL STUDIES OF ANTISOCIAL BEHAVIOR

Neurological studies of patients suffering trauma to discrete brain regions have provided invaluable data on neural mechanisms predisposing to antisocial behavior. An inevitable limitation of imaging findings is that they are correlational, while, in contrast, the natural accidents that comprise neurological findings bear more directly on causality. Intriguingly, findings from these studies converge with evidence from brain imaging studies, particularly with respect to the PFC.

Two key prefrontal neurological syndromes that bear on antisocial behavior have been delineated on the basis of the timing of neurological damage, and give rise to slightly different antisocial outcomes. 'Acquired sociopathy', in which accidental damage occurs to the ventromedial PFC in adulthood, has been shown to result in pseudo-psychopathic, disinhibited, antisocial behavior (Damasio *et al.*, 1990; Damasio, 1994), together with bad decision-making and reduced anticipatory skin conductance

responses to stimuli predicting negative outcomes. Nevertheless, with some exceptions (e.g. Blair and Cipollotti, 2000) these patients do not generally exhibit impairments in moral judgment. For example, patient E.V.R. suffered damage to the ventromedial PFC at the age of 35 years, and consequently manifested significant antisocial behavior and reduced skin conductance responsivity to socially meaningful stimuli (Damasio *et al.*, 1990), yet was unimpaired on a moral reasoning task and showed good abstract social insight (Saver and Damasio, 1991).

In the second syndrome of developmental sociopathy, prefrontal damage early in childhood is similarly associated with a history of antisocial and aggressive behavior together with reduced anticipatory skin conductance responses to stimuli associated with punishment that extends throughout childhood and into adulthood. Unlike acquired sociopathy, however, developmental sociopathy is associated with significant impairments in moral reasoning and judgment. For example, two case studies reported by Anderson *et al.*, (1999) show that lesions to either the polar or ventromedial PFC occurring in the first 16 months of life result in lifelong psychopathic-like antisocial behavior, and also impaired social and moral reasoning as assessed by Kohlberg's moral judgment task. These studies would suggest, therefore, that the PFC, particularly polar and ventromedial sectors, are critically involved in the development (but not necessarily retention) of moral reasoning.

Brain imaging and neurological findings on antisocial behavior show convergence in other ways. The somatic marker hypothesis argues that somatic states associated with previous stimuli/events provide an effective, automatic mechanism to facilitate choice of response options (Damasio *et al.*, 1990; Damasio, 1994). It is further argued that damage to the ventromedial PFC effectively deactivates this mechanism, resulting in poor decision-making and antisocial behavior (Damasio *et al.*, 1990; Bechara *et al.*, 1997). These findings from neurological patients gain some support from the imaging literature. Individuals with APD have been found by MRI to have both a reduced volume of the PFC together with reduced skin conductance during a social stressor that elicits somatic marker states of embarrassment, shame and guilt (Raine *et al.*, 2000). Furthermore, the antisocials with the greatest prefrontal volume reduction show the greatest autonomic impairment. Different clinical neuroscience paradigms consequently converge on a common conclusion that prefrontal cortical impairment is a significant risk factor for the development of antisocial behavior.

NEURAL BASIS TO MORAL JUDGMENTS

Behavior that breaks the moral guidelines set down by society is a fundamental feature of antisocial disorders, and almost defines criminal behavior. In this context,

recent imaging research is beginning to identify which cortical areas are activated when subjects perform tasks involving moral conundrums. This section provides a brief overview of what we have learnt so far about brain mechanisms subserving moral decision-making from 12 fMRI studies. As will be seen, a wide variety of tasks have been used asking somewhat different questions on the neural correlates of morality. Despite this diversity, a number of key brain areas appear to be a common denominator for moral information-processing.

Regions consistently activated—medial PFC, angular gyrus and ventral PFC

The ground-breaking study in this area (Greene *et al.*, 2001) focused on the specific difference between making judgments (i.e. 'appropriate' or 'inappropriate') on 'moral personal' dilemmas (e.g. throwing a person out of a sinking lifeboat to save others), and 'moral impersonal' dilemmas (e.g. keeping money found in a lost wallet). Moral dilemmas involving a personal component, compared with both impersonal moral dilemmas and nonmoral dilemmas, activated the medial frontal gyrus (BA 9 and 10), the posterior cingulate (BA 31) and both left and right angular gyri (BA 39). This initial study suggested that these structures play a central role in the emotional processes that influence personal moral decision-making.

Studies since 2001 have confirmed the importance of the medial PFC, angular gyrus and posterior cingulate in processing moral stimuli, and at the same time implicated a further structure—the ventral PFC. The medial PFC (and the frontal pole, BA 10) is activated by passive viewing of pictures depicting moral vs nonmoral violations (Moll *et al.*, 2002a; Harenski and Hamann, 2006), making judgments on auditory moral vs nonmoral sentences (Oliveira-Souza and Moll, 2000), passive viewing of morally disgusting vs nonmorally disgusting statements (Moll *et al.*, 2005); difficult vs easy moral dilemmas (Greene *et al.*, 2004), moral decision-making vs semantic decision-making (Heekeren *et al.*, 2003), personal vs impersonal moral dilemmas (Green *et al.*, 2004), judgment on moral vs non-moral actions (Borg *et al.*, 2006) and 'utilitarian' moral decision-making (e.g. acceptance of loss of life for the greater good) vs 'nonutilitarian' decision-making (prohibiting a loss of life even though more lives could be saved—Greene *et al.*, 2004). Overall, with only a few exceptions, studies consistently observe activation of fronto-polar cortex (particularly the medial aspects of BA 10) in moral judgment tasks.

The angular gyrus (BA 39—in some studies labeled as posterior superior temporal gyrus) lying in the parietal lobe at the intersection of temporal, parietal and occipital cortices, surrounds the tip of the posterior superior temporal sulcus and is a second region that shows robust activation across different moral judgment tasks. Angular gyral activation initially observed by Greene *et al.* (2001)

has also been observed in passive viewing of pictures depicting moral vs nonmoral violations (Moll *et al.*, 2002a; Harenski and Hamann 2006), making judgments on auditory moral vs nonmoral sentences (Oliveira *et al.*, 2000), moral vs semantic decision-making (Heekeren *et al.*, 2003; replicated in Heekeren *et al.*, 2005), personal vs impersonal moral dilemmas (Greene *et al.*, 2004), judgments on moral vs nonmoral actions (Borg *et al.*, 2006) and difficult vs easy moral judgments (Greene *et al.*, 2004). In addition, Moll *et al.* (2002b) found activation in the area of the superior temporal sulcus bordering the angular gyrus when responding to unpleasant moral vs unpleasant non-moral statements. The weight of support for angular gyral involvement in moral tasks, in association with the posterior superior temporal sulcus, is consequently as strong as that for medial PFC involvement.

One additional brain region that could not be imaged in the initial study by Greene *et al.* (2001) due to susceptibility artifact, yet which is being increasingly implicated in moral judgment tasks, is the ventral PFC. This region encompasses the OFC and the gyrus rectus (also broadly termed ventrolateral and ventromedial, respectively). Activation in this region has been found during passive viewing of pictures depicting moral vs non-moral violations (Moll *et al.*, 2002a—right orbitofrontal), responding to unpleasant moral vs unpleasant nonmoral statements (Moll *et al.*, 2002b—gyrus rectus and orbitofrontal), passive viewing of morally disgusting vs non-morally disgusting statements (Moll *et al.*, 2005—orbitofrontal bilaterally), judgments on moral vs non-moral actions (Borg *et al.*, 2006—orbitofrontal), 'automatic' moral judgment to high vs low immoral stimuli (Luo *et al.*, 2006—medial orbitofrontal) and moral vs semantic decision-making (Heekeren *et al.*, 2003—ventromedial; replicated in Heekeren *et al.*, 2005).

Regions less consistently activated—posterior cingulate, amygdala and temporal pole

While the polar/medial PFC, ventral PFC and angular gyrus encapsulate areas with the strongest evidence for activation during moral tasks, three other regions also need to be considered. Activation of the posterior cingulate has been observed during moral personal vs impersonal dilemmas (Greene *et al.*, 2001), moral vs semantic decision-making (Heekeren *et al.*, 2005) and passive viewing of pictures depicting moral vs non-moral violations (Moll *et al.*, 2002a; Harenski and Hamann 2006). In addition, Green *et al.* (2004) observed consistent activation of the posterior cingulate across all three of their experimental moral decision-making conditions/comparisons (personal vs impersonal, difficult vs easy and utilitarian vs non utilitarian). Several studies have also reported amygdala activation (Moll *et al.*, 2002a; Greene *et al.*, 2004; Berthoz *et al.*, 2006; Harenski and Hamann 2006; Luo *et al.*, 2006). The temporal pole has also been activated in some

studies (Oliveira-Souza *et al.*, 2000; Moll *et al.*, 2002b; Heekeren *et al.*, 2003; Heekeren *et al.*, 2005). In contrast, two areas that are centrally associated with cognitive-affective processing yet which have (with notable exceptions) not been activated in most studies are the anterior cingulate (Berthoz *et al.*, 2006; Greene *et al.*, 2004) and the insula (Moll 2002a; Greene *et al.*, 2004).

A notable feature of the replicated activation findings for the polar/medial PFC, ventromedial/orbital PFC, angular gyrus, posterior cingulate and to some extent the amygdala in moral tasks is that studies differ quite widely on viewing conditions (active vs passive), task requirements, and emotion/cognitive control tasks. The fact that activation is found across diverse conditions attests to the robustness of findings for these particular structures. This in turn suggests that they form a core of the moral neural circuit, although other structures may play more limited roles in certain cases of moral decision-making. As one example, the fact that the anterior cingulate is activated during difficult compared to easy moral decision-making has been interpreted as consistent with the involvement of this area in cognitive conflict (Greene *et al.*, 2004).

The regulation of moral emotions

The above studies provide important clues as to the neural circuit underlying moral emotions and cognitions. A different question that can be asked concerns which brain areas are involved in the regulation of moral emotions. In addressing this issue, Harenski and Hamann (2006) not only assessed activation during unpleasant moral vs unpleasant nonmoral social picture viewing, but also requested participants to suppress their emotional reactions to both sets of stimuli. As expected, the two brain areas activated by moral (vs nonmoral) conditions were the angular gyrus and the posterior cingulate. In contrast, suppression of emotion to pictures of moral transgressions leads to a reduction in amygdala activation and an increase in polar/medial PFC (area 10) activation. These findings suggest a unique activation role for area 10 of the PFC in both the process of moral decision-making and in the regulation of moral emotions, while deactivation of the amygdala during down-regulation of moral emotions provides further credence to its active involvement in the generation of moral emotions.

MORAL CIRCUITRY AND ANTISOCIAL BEHAVIOR IN AN EVOLUTIONARY CONTEXT

It is becoming increasingly clear that moral judgments are not the sole product of thoughtful introspection conducted in isolation of emotion. In contrast, the imaging literature would suggest that brain systems underlying affective as well as cognitive processes are active when individuals weigh their actions within a moral context.

Furthermore, there is likely a complex interplay between cognitions and emotions during the formulation of a moral decision, blurring the distinction between thinking and feeling, at least in modern-day man.

It is likely that some (if not many) of our moral values are shrouded in a deep evolutionary history where emotions—not cognitions—constituted the driving force of moral action. The astonishing success of early hominids was heavily predicated on reciprocal altruism and a resource-sharing social structure. Nevertheless, selfishness (taking but not giving resources) can constitute a competing evolutionary stable strategy that has to be kept in check for the survival of the species. Negative moral emotions likely evolved to counteract the breaking of social conventions. Moral feelings of indignation, disdain, disgust and contempt can give rise to the stronger emotions of outrage and vengeance that then give rise to ostracization of the cheat from the social group, injury or even death. At this level, morality is largely emotion-driven, relatively automatic, and has little or no higher cognitive control component in early hominids. As hominid society became more complex, higher-order cognitive processes likely became increasingly important for both dealing with more complex moral dilemmas, and for regulating the expression of moral emotions.

Despite the evolution of social mechanisms to deter antisocial 'cheating' behavior, it has been argued that antisocial behavior is an evolutionary stable strategy—a pre-programmed behavioral approach that maximizes reproductive fitness. Psychopathy has been viewed as the full expression of this 'cheating' strategy (Raine, 1993). At low base rates within the population, psychopaths can be successful in extracting resources from other individuals before moving on to other social groups to avoid the consequences of moralistic rage and retributive justice. Psychopathic traits of superficial charm, egocentrism, manipulation, pathological lying and deception, promiscuous sexual behavior, lack of remorse and guilt, superficial relationships and general parasitic lifestyle are viewed as key components of this evolutionary stable strategy that are observable at a surface level (Raine, 1993). Importantly, psychopaths adopt a transient, unstable, 'stimulation-seeking' lifestyle, moving from one place to another to avoid ultimate detection—an essential antidote to the moral medicine that would otherwise be metered out to them.

In this evolutionary context, an essential component of this successful cheating strategy must be a gene machine that lacks a core moral sense. One way to create such a cheating machine would be to engineer individuals lacking the neural circuitry essential for moral feelings and behavior. One prediction generated by this model is that antisocial and psychopathic individuals would manifest impairments in the brain mechanism requisite for morals, particularly those neural processes critical to the

experiencing of moral emotions—the brakes on rule-breaking behavior.

NEURAL MODELS OF MORALITY AND ANTISOCIALITY

The review outlined above concludes that the brain regions most implicated to date in antisocial, aggressive and psychopathic behavior are the prefrontal (dorsolateral and ventral) and temporal cortices. Some evidence also exists implicating the amygdala, hippocampus, angular gyrus and anterior cingulate. It has also been argued that the best-replicated neural correlates of morality are the polar/medial PFC, ventral PFC and angular gyrus, with significant support also for the posterior cingulate and amygdala. We also argue that a critical driving force of antisocial and psychopathic behavior is a disruption to the neural circuitry underlying moral thinking and feeling. Figure 1 juxtaposes these two sets of empirical data to create an initial neural model of morality and antisociality, highlighting those regions impaired *only* in antisocial populations (red), areas activated *only* by moral judgment tasks (green) and areas common to *both* antisociality and morality (yellow).

It can be seen both that there are substantial areas of overlap between antisocial/psychopathic behavior and moral judgment-emotion, and also significant differences. Brain regions common to both include ventral and polar/medial PFC sectors, the amygdala and angular gyrus/posterior superior temporal gyrus. A key difference is that while there is increasing evidence for hippocampal and anterior cingulate impairment in antisocial/psychopathic individuals, moral studies consistently fail to observe selective activation in these structures. Similarly, there is some replicable evidence implicating the posterior cingulate in moral judgment tasks, but evidence implicating this region in antisocial behavior is to date sparse. A further qualification is that only two studies have documented reduced functioning in the angular gyrus in antisocial populations, although few studies have explored this parietal structure which should be a target region-of-interest in future imaging studies.

The partial overlap of structures implicated in antisocial populations and moral judgment tasks gives rise to the hypothesis that *some* of the brain impairments found in antisocial individuals disrupt moral emotion/decision-making, which in turn predisposes the individual to rule-breaking, antisocial behavior. A critical question raised by this theoretical perspective of antisocial behavior concerns which component of 'morality' is impaired—cognition (i.e. moral 'reasoning'), emotion (i.e. moral 'feelings') or both?

A tentative answer would be that the emotional component is most impaired in antisocial, psychopathic populations. Regarding basic cognitive processes involved in moral decision-making, at a fundamental level there is

little question that almost all criminal and psychopathic individuals know right from wrong. While some evidence exists for a difference in level of moral reasoning in delinquent, criminal and psychopathic groups (Raine, 1993; Blair, 1995), antisocial behavior could cause differences in moral thinking, rather than vice versa. That is, living an antisocial way of life may change moral thinking to justify the individual's repeated antisocial actions and reduce cognitive dissonance. Furthermore, it has also been argued that psychopaths show excellent (not poor) moral reasoning ability when discussing hypothetical situations—their real failure comes in applying their excellent moral conceptual formulations to guiding their own behavior (Cleckley, 1976).

The feeling of what's right and wrong

Given the above, it is suggested that it is predominantly the *feeling* of what is moral that is deficient in antisocial groups, rather than the *knowing* of what is moral. This moral feeling, centered on the PFC and amygdala, is the engine that translates the cognitive recognition that an act is immoral into behavioral inhibition—and it is this engine that functions less well in antisocial, violent and psychopathic individuals.

We also hypothesize that while deficits in the affective component of morality is the primary impairment in antisocial individuals, cognitive components of morality could also be compromised for three reasons. First, both the polar/medial PFC and posterior cingulate have been shown to play an important role in self-appraisal and self-reflection (Ochsner *et al.*, 2005; Johnson *et al.*, 2006), while the OFC is also involved in the process of self-perception and insight (Beer *et al.*, 2006). If an individual is unable to relate back onto themselves the negative emotion associated with the thought of perpetrating an immoral act due to impairments to either the medial PFC or posterior cingulate, they may become predisposed to rule-breaking behavior, despite intact emotional processing. Second, cognition and emotion in moral decision-making cannot be easily dissociated. The medial PFC is activated during the suppression of moral emotions (Harenski and Hamann 2006). If an individual lacks this regulatory control, there may be an inability to down-regulate moral outrage triggered by a third party's negative acts, resulting in impulsive, reactive aggression by that individual, and/or more planned, controlled retaliatory actions. Third, and relatedly, the angular gyrus has been speculated to be associated with a sense of responsibility for one's actions (Borg *et al.*, 2006); while intact moral emotions may normally place a brake on rule-breaking behavior, the lack of a sense of responsibility may move the individual more in an immoral direction if the rewards are sufficient. Consequently, both emotional and cognitive components of the morality

circuit may be implicated in antisocial, psychopathic behavior.

CONCLUSIONS AND SUMMARY

In summary, we have argued the following:

- (i) brain regions compromised in antisocial, violent and psychopathic populations include both dorsal and ventral regions of the PFC, amygdala, hippocampus, angular gyrus, anterior cingulate and temporal cortex including the superior temporal gyrus;
- (ii) regions activated during moral decision-making in normals include the polar/medial PFC, ventral PFC, angular gyrus, amygdala and posterior cingulate;
- (iii) brain areas associated with both moral reasoning and antisocial behavior significantly overlap;
- (iv) the rule-breaking, immoral behavior of antisocial and psychopathic individuals may in part be due to impairments in those brain regions subserving moral cognition and emotion;
- (v) while impairments to the moral emotional system may be primary in antisocials, disruption of moral cognitive and cognitive-emotional systems are also possible.

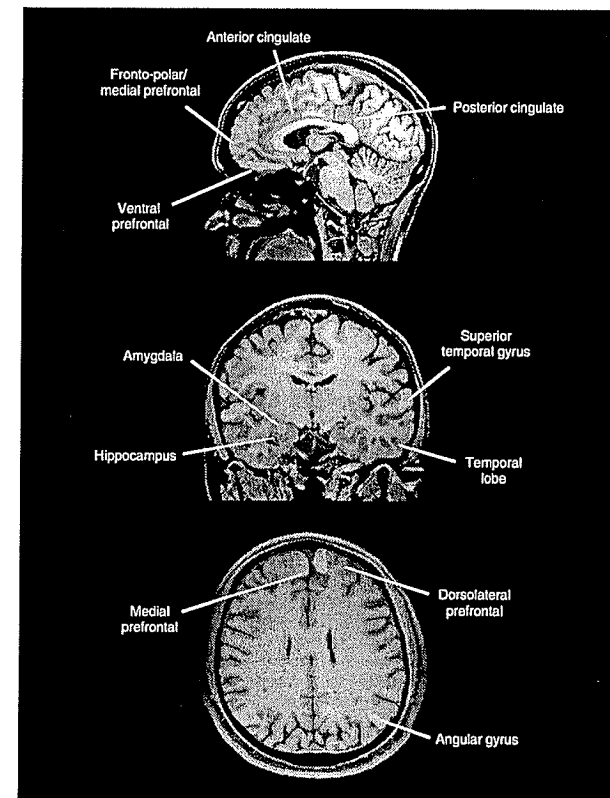

Fig. 1 A schematic diagram of brain regions impaired only in antisocial groups (red), activated only in moral decision-making (green) and regions common to both antisocial behavior and moral decision-making (yellow).

This neuro-moral theory of antisocial, violent and psychopathic behavior must be regarded as provisional. The precise foci of the likely multiple neural deficits in antisocial groups (particularly within the large regions comprising prefrontal and temporal cortex) remains to be delineated, while an understanding of the neural basis to moral decision-making is clearly still in its infancy. For example, there are hints that temporal pole impairment/activation may be implicated in both antisociality/morality, respectively, yet, limitations in the evidence to date precluded inclusion in Figure 1. A compromised moral circuit will be only one of multiple etiological processes ultimately found to predispose to the complex constructs of antisocial/aggressive/psychopathic behavior. Interactions between neural and social risk factors for antisocial behavior cannot be ignored (Raine *et al.*, 1997b; Caspi *et al.*, 2002), raising yet another layer of complexity to a full elucidation of antisocial disorders.

Despite these caveats, we believe that a neural moral hypothesis of antisocial disorders is worthy of examination in future studies. Neuroscientists and lawyers alike are beginning to raise important questions about the implications of new neuroscience knowledge for society, the law, and civil liberties (Morse, 2004), leading to the beginning of a new sub-discipline of 'neuroethics' (Farah, 2004). Psychopaths may not be 'morally insane' in any strict legal sense as they are cognitively capable of distinguishing right from wrong, but if they lack the capacity for the *feeling* of what is moral due to neurobiological impairments beyond their control, are they *fully* responsible for their criminal behavior? If not, what are the implications for punishment and our concepts of both justice and retribution? This challenging question that lies at the interface of law, neuroscience and neuroethics, begs for further enlightenment from future systematic imaging research on both morality-processing and antisocial behavior.

Conflict of Interest

None declared.

REFERENCES

- Amen, D.G., Stubblefield, M., Carmichael, B., Thisted, R. (1996). Brain SPECT findings and aggressiveness. *Annals of Clinical Psychiatry*, 8, 129–37.
- Anderson, S.W., Bechara, A., Damasio, H., Tranel, D., Damasio, A.R. (1999). Impairment of social and moral behavior related to early damage in human prefrontal cortex. *Nature Neuroscience*, 2, 1032–7.
- Barkataj, I., Kumari, V., Das, M., Taylor, P., Sharma, T. (2006). Volumetric structural brain abnormalities in men with schizophrenia or antisocial personality disorder. *Behavioral Brain Research*, 15, 239–47.
- Beer, J.S., John, O.P., Scabini, D., Knight, R.T. (2006). Orbitofrontal cortex and social behavior: integrating self-monitoring and emotion-cognition interactions. *Journal of Cognitive Neuroscience*, 18, 871–9.
- Bechara, A., Damasio, H., Tranel, D., Damasio, A.R. (1997). Deciding advantageously before knowing the advantageous strategy. *Science*, 275, 1239–43.
- Berthoz, S., Grezes, J., Armony, J.L., Passingham, R.E., Dolan, R.J. (2006). Affective response to one's own moral violations. *NeuroImage*, 31, 945–50.
- Birbaumer, N., Viet, R., Lotze, M., *et al.* (2005). Deficient fear conditioning in psychopathy: a functional magnetic resonance imaging study. *Archives of General Psychiatry*, 62, 799–805.
- Blair, R.J.R. (1995). A cognitive developmental approach to morality – investigating the psychopath. *Cognition*, 57, 1–29.
- Blair, R.J.R., Cipolletti, L. (2000). Impaired social response reversal. A case of "acquired sociopathy". *Brain*, 123, 1122–41.
- Borg, J.S., Hynes, C., Van Horn, J., Grafton, S., Sinnott-Armstrong, W. (2006). Consequences, action, and intention as factors in moral judgments: an fMRI investigation. *Journal of Cognitive Neuroscience*, 18, 803–17.
- Brower, M.C., Price, B.H. (2001). Advances in neuropsychiatry: neuropsychiatry of frontal lobe dysfunction in violent and criminal behaviour: a critical review. *Journal of Neurology, Neurosurgery, and Psychiatry*, 71, 720–726.
- Caspi, A., McClay, J., Moffitt, T., *et al.* (2002). Role of genotype in the cycle of violence in maltreated children. *Science*, 297, 851–4.
- Cleckley, H. (1976). *The mask of sanity* 5th edn, St Louis: Mosby.
- Critchley, H.D., Simmons, A., Daly, E. M., *et al.* (2000). Prefrontal and medial temporal correlates of repetitive violence to self and others. *Biological Psychiatry*, 15, 928–34.
- Damasio, A. (1994). *Descartes' error: Emotion, reason, and the human brain*. New York: Putnam.
- Damasio, A.R., Tranel, D., Damasio, H. (1990). Individuals with sociopathic behavior caused by frontal damage fail to respond autonomically to social stimuli. *Behavioral Brain Research*, 41, 81–94.
- Farah, M.J. (2004). Neuroethics: a guide for the perplexed. *Cerebrum*, 6, 29–38.
- Dolan, M.C., Deakin, J.F.W., Roberts, N., Anderson, I.M. (2002). Quantitative frontal and temporal structural MRI studies in personality-disordered offenders and control subjects. *Psychiatry Research Neuroimaging*, 116, 133–49.
- Getra, G., Calbani, B., Zalimovic, A., *et al.* (1998). Regional cerebral blood flow and comorbid diagnosis in abstinent opioid addicts. *Psychiatry Research*, 26, 117–26.
- Goethals, I., Audenaert, K., Jacobs, F., *et al.* (2005). Brain perfusion SPECT in impulsivity-related personality disorders. *Behavioral Brain Research*, 157, 187–92.
- Gomez-Beldarrain, M., Harries, C., Garcia-Monco, J.C., Ballus, E., Grafman, J. (2004). Patients with right frontal lesions are unable to assess and use advice to make predictive judgments. *Journal of Cognitive Neuroscience*, 16, 74–89.
- Goyer, P.F., Andreason, P.J., Semple, W.E., *et al.* (1994). Positron-emission tomography and personality disorders. *Neuropsychopharmacology*, 10, 21–8.
- Greene, J.D., Nystrom, L.E., Engell, A.D., Darley, J.M., Cohen, J.D. (2004). The neural bases of cognitive conflict and control in moral judgment. *Neuron*, 44, 389–400.
- Greene, J.D., Sommerville, R.B., Nystrom, L.E., Darley, J.M., Cohen, J.D. (2001). An fMRI investigation of emotional engagement in moral judgment. *Science*, 293, 2105–8.
- Harenski, C.L., Hamann, S. (2006). Neural correlates of regulating negative emotions related to moral violations. *NeuroImage*, 30, 313–24.
- Heekeren, H.R., Wartenburger, I., Schmidt, H., Prehn, K., Schwintowski, H.P., Villringer, A. (2005). Influence of bodily harm on neural correlates of semantic and moral decision-making. *NeuroImage*, 24, 887–97.
- Heekeren, H.R., Wartenburger, I., Schmidt, H., Schwintowski, H.P., Villringer, A. (2003). An fMRI study of simple ethical decision-making. *Neuroreport*, 14, 1215–9.
- Hirono, N., Mega, M.S., Dinov, I.D., Mishkin, F., Cummings, J.L. (2000). Left frontotemporal hypoperfusion is associated with aggression in patients with dementia. *Archives of Neurology*, 57, 861–6.
- Horn, N.R., Dolan, M., Elliott, R., Deakin, J.F.W., Woodruff, P.W.R. (2003). Response inhibition and impulsivity: an fMRI study. *Neuropsychologia*, 41, 1959–66.
- Johnson, M.K., Raye, C.R., Mitchell, K.J., Touryan, S.R., Greene, E.J., Nolen-Hoeksema, S. (2006). Dissociating medial frontal and posterior cingulate activity during self-reflection. *Social, Cognitive, and Affective Neuroscience*, 1, 64.
- Juhász, C., Behen, M.E., Muzik, O., Chugani, D.C., Chugani, H.T. (2001). Bilateral medial prefrontal and temporal neocortical hypometabolism in children with epilepsy and aggression. *Epilepsia*, 42, 991–1001.
- Kiehl, K.A., Smith, A.M., Hare, R.D., Mendrek, A., Forster, B.B., Brink, J. (2001). Limbic abnormalities in affective processing by criminal psychopaths as revealed by functional magnetic resonance imaging. *Biological Psychiatry*, 50, 677–84.
- Kiehl, K.A., Smith, A.M., Mendrek, A., Forster, B.B., Hare, R.D., Liddle, P.F. (2004). Temporal lobe abnormalities in semantic processing by criminal psychopaths as revealed by functional magnetic resonance imaging. *Psychiatry Research Neuroimaging*, 132, 27–42.
- Krueci, M.J.P., Casanova, M.F., Mannheim, G., Johnson-Bilder, A. (2004). Reduced temporal lobe volume in early onset conduct disorder. *Psychiatry Research Neuroimaging*, 132, 1–11.
- Kumari, V., Das, M., Hodgins, S., *et al.* (2006). Association between violent behavior and impaired prepulse inhibition of the startle response in antisocial personality disorder and schizophrenia. *Behavioral Brain Research*, 158, 159–66.
- Kuruoglu, A.C., Azikan, Z., Vural, G., Karatas, M. (1996). Single photon emission computerized tomography in chronic alcoholism: antisocial personality disorder may be associated with decreased frontal perfusion. *British Journal of Psychiatry*, 169, 348–54.
- Laakso, M.P., Gunning-Dixon, F., Vaurio, O., Repo-Tiihonen, E., Soininen, H., Tiihonen, J. (2002). Prefrontal volumes in habitually violent subjects with antisocial personality disorder and type 2 alcoholism. *Psychiatry Research: Neuroimaging*, 114, 95–102.
- Laakso, M.P., Vaurio, O., Koivisto, E., Savolainen, L., Eronen, M., Aronen, H.J. (2001). Psychopathy and the posterior hippocampus. *Behavioral Brain Research*, 118, 187–93.
- Luo, Q.A., Nakić, M., Wheatley, T., Richell, R., Martin, A., Blair, R.J.R. (2006). The neural basis of implicit moral attitude – An IAT study using event-related fMRI. *NeuroImage*, 30, 1449–57.
- Mances, F., Sahakian, B., Clark, L., *et al.* (2002). Decision-making processes following damage to the prefrontal cortex. *Brain*, 125, 624–39.
- Moll, J., Oliveira-Souza, R., Bramati, I. E., Grafman, J. (2002a). Functional networks in emotional moral and nonmoral social judgments. *NeuroImage*, 16, 696–703.
- Moll, J., Oliveira-Souza, R., Eslinger, P.J., *et al.* (2002b). The neural correlates of moral sensitivity: a functional magnetic resonance imaging investigation of basic and moral emotions. *Journal of Neuroscience*, 22, 2730–6.
- Moll, J., Oliveira-Souza, R., Moll, F. T., *et al.* (2005). The moral affiliations of disgust – A functional MRI study. *Cognitive and Behavioral Neurology*, 18, 68–78.
- Morse, S. J. (2004). New neuroscience, old problems: legal implications of brain science. *Cerebrum*, 6, 81–90.
- Muller, J.L., Sommer, M., Wagner, V., *et al.* (2003). Abnormalities in emotion processing within cortical and subcortical regions in criminal psychopaths: evidence from a functional magnetic resonance imaging study using pictures with emotional content. *Psychiatry Research Neuroimaging*, 54, 152–162.
- New, A.S., Hazlett, E.A., Buchsbaum, M.S., *et al.* (2002). Blunted prefrontal cortical 18F-fluorodeoxyglucose positron emission tomography response to meta-chlorophenylpiperazine in impulsive aggression. *Archives of General Psychiatry*, 59, 621–9.
- Ochsner, K.N., Beer, J.S., Robertson, E.R., *et al.* (2005). The neural correlates of direct and reflected self-knowledge. *NeuroImage*, 28, 797–814.
- Oder, W., Goldenberg, G., Spatt, J., Podreka, I., Binder, H., Descke, L. (1992). Behavioural and psychosocial and regional cerebral blood flow: a SPECT study. *Journal of Neurology, Neurosurgery, and Psychiatry*, 55, 475–80.
- Oliveira-Souza, R., Moll, J. (2000). The moral brain: functional MRI correlates of moral judgment in normal adults. *Neurology*, 54, 252.
- Pietrini, P., Guazzelli, M., Basso, G., Jaffe, K., Grafman, J. (2000). Neural correlates of imaginal aggressive behavior assessed by positron emission tomography in healthy subject. *American Journal of Psychiatry*, 157, 1772–81.
- Raine, A. (1993). *The psychopathology of crime: Criminal behavior as a clinical disorder*. San Diego: Academic Press.
- Raine, A., Brennan, P.A., Farrington, D.P., Mednick, S.A. (1997b). *Biosocial bases of violence*. New York: Plenum.
- Raine, A., Buchsbaum, M., LaCasse, L. (1997a). Brain abnormalities in murderers indicated by positron emission tomography. *Biological Psychiatry*, 42, 495–508.
- Raine, A., Ishikawa, S.S., Arce, E., *et al.* (2004). Hippocampal structural asymmetry in successful psychopaths. *Biological Psychiatry*, 55, 185–91.
- Raine, A., Lenze, T., Bihrlé, S., LaCasse, L., Colletti, P. (2000). Reduced prefrontal gray matter volume and reduced autonomic activity in antisocial personality disorder. *Archives of General Psychiatry*, 57, 119–27.
- Raine, A., Meloy, J.R., Bihrlé, S., Stoddard, J., LaCasse, L., Bushbaum, M.S. (1998). Reduced prefrontal and increased subcortical brain functioning assessed using positron emission tomography in predatory and affective murderers. *Behavioral Science and the Law*, 16, 319–32.
- Raine, A., Park, S., Lenze, T., *et al.* (2001). Reduced right hemisphere activation in severely abused violent offenders during a working memory task: An fMRI study. *Aggressive Behavior*, 27, 111–129.
- Rolls, E.T., Hornak, J., Wade, D., McGrath, J. (1994). Emotion-related learning in patients with social and emotional changes associated with frontal lobe damage. *Journal of Neurology, Neurosurgery, and Psychiatry*, 57, 1518–24.
- Saver, J.L., Damasio, A.R. (1991). Preserved access and processing of social knowledge in a patient with acquired sociopathy due to ventromedial frontal damage. *Neuropsychologia*, 29, 1241–9.
- Schneider, F., Habel, U., Kessler, C., Posse, S., Grodd, W., Müller-Gärtner, H.W. (2000). Functional imaging of conditioned aversive emotional responses in antisocial personality disorder. *Neuropsychobiology*, 42, 192–201.
- Sidenvurm, D., Pounds, T.R., Globus, A., Valk, P.E. (1997). Abnormal temporal lobe metabolism in violent subjects: correlation of imaging and neuropsychiatric findings. *American Journal of Neuroradiology*, 18, 625–31.
- Siever, L.J., Buchsbaum, M.S., New, A.S., *et al.* (1999). d,l-fenfluramine response in impulsive personality disorder assessed with [18F]fluorodeoxyglucose positron emission tomography. *Neuropsychopharmacology*, 20, 413–23.
- Soderstrom, H., Hultin, L., Tullberg, M., Wikkelso, C., Ekholm, S., Forsman, A. (2002). Reduced frontotemporal perfusion in psychopathic personality. *Psychiatry Research Neuroimaging*, 114, 81–94.
- Soderstrom, H., Tullberg, M., Wikkelso, C., Ekholm, S., Forsman, A. (2000). Reduced regional cerebral blood flow in non-psychotic violent offenders. *Psychiatry Research: Neuroimaging*, 98, 29–41.
- Sterzer, P., Stadler, C., Krebs, A., Kleinschmidt, A., Poustka, F. (2005). Abnormal neural responses to emotional visual stimuli in adolescents with conduct disorder. *Biological Psychiatry*, 57, 7–15.
- Tiihonen, J., Hodgins, S., Vaurio, O. (2000). Amygdaloid volume loss in psychopathy. *Society for Neuroscience Abstracts*, 2017.
- Trimble, M.R., Van Elst, L.T. (1999). On some clinical implications of the ventral striatum and the extended amygdala. Investigations of aggression. *Annals of the New York Academy of Sciences*, 877, 628–446. Review.

- Van Elst, L.T., Woermann, F.G., Lemieux, L., Thompson, P.J., Trimble, M.R. (2000). Affective aggression in patients with temporal lobe epilepsy: a quantitative MRI study of the amygdala. *Brain*, 123, 234-43.
- Veit, R., Flor, H., Erb, M., et al. (2002). Brain circuits involved in emotional learning in antisocial behavior and social phobia in humans. *Neuroscience Letters*, 328, 233-6.
- Volkow, N.D., Tancredi, L.R., Grant, C., et al. (1995). Brain glucose metabolism in violent psychiatric patients: A preliminary study. *Psychiatry Research: Neuroimaging*, 61, 243-53.
- Volkow, N.D., Tancredi, L.R. (1987). Neural substrates of violent behavior. A preliminary study with positron emission tomography. *British Journal of Psychiatry*, 151, 668-73.
- Vollm, B., Richardson, P., Stirling, J., et al. (2004). Neurobiological substrates of antisocial and borderline personality disorders: preliminary result of a functional fMRI study. *Criminal Behavior and Mental Health*, 14, 39-54.
- Woermann, F.G., Van Elst, L.T., Koepp, M.J., et al. (2000). Reduction of frontal neocortical grey matter associated with affective aggression in patients with temporal lobe epilepsy: an objective voxel by voxel analysis of automatically segmented MRI. *Journal of Neurology, Neurosurgery, and Psychiatry*, 68, 162-169.
- Wong, M.T., Fenwick, P.B., Lumsden, J., et al. (1997a). Positron emission tomography in male violent offenders with schizophrenia. *Psychiatry Research*, 68, 111-23.
- Wong, M.T., Lumsden, J., Fenton, G.W., Fenwick, P.B. (1997b). Neuroimaging in mentally abnormal offenders. *Issues Criminology and Legal Psychology*, 27, 49-58.
- Yang, Y., Raine, A., Lencz, T., Bihle, S., LaCasse, L., Colletti, P. (2005). Volume reduction in prefrontal gray matter in unsuccessful criminal psychopaths. *Biological Psychiatry*, 57, 1103-8.
- Yang, Y., Raine, A., Narr, K.L., et al. (2006a). Successful and unsuccessful psychopaths: neuroanatomical similarities and differences. *Human Brain Mapping* [Abstract].
- Yang, Y., Raine, A., Narr, K.L., Lencz, T., Toga, A.W. (2006b). Amygdala volume reduction in psychopaths. *Society for Research in Psychopathology* [Abstract].